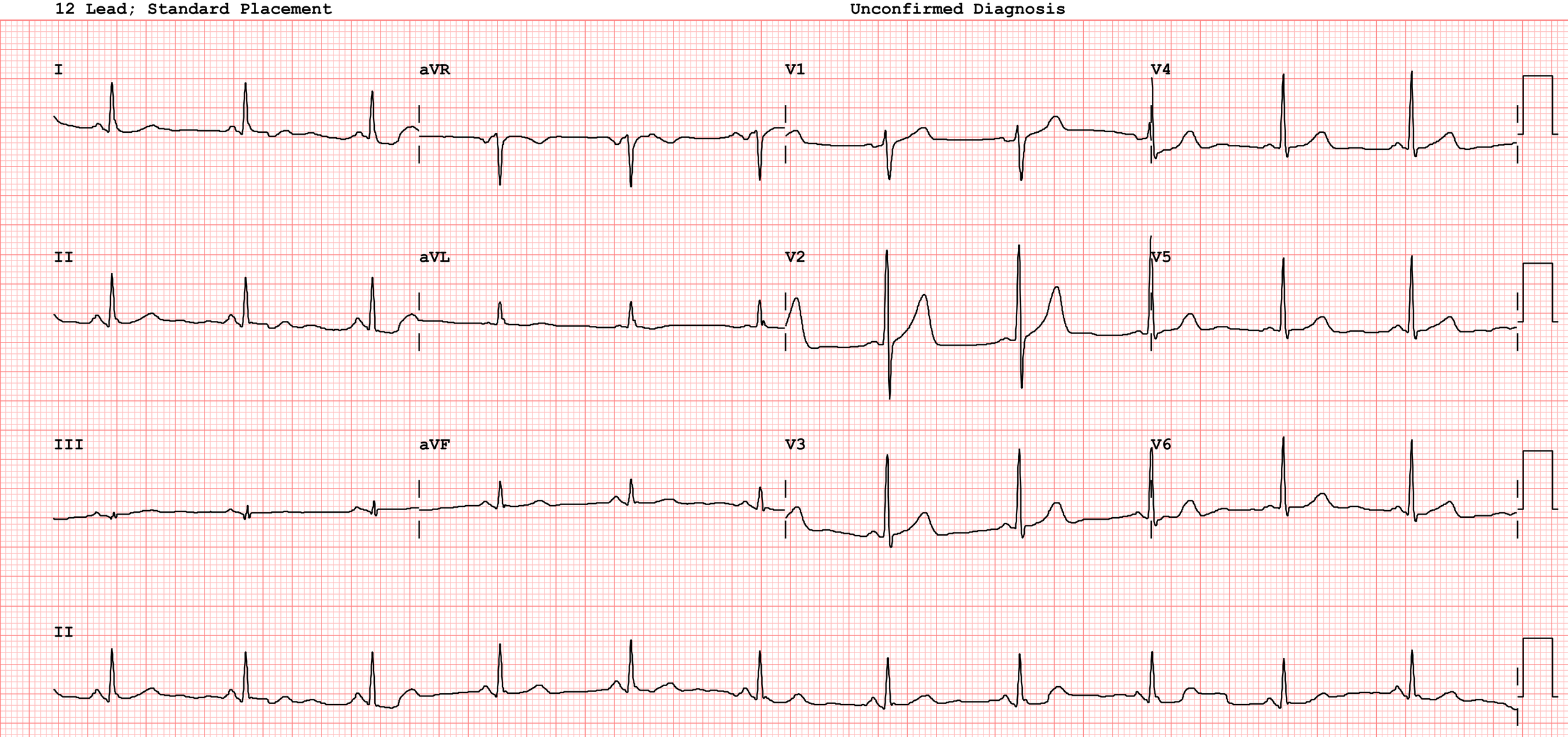
SURAM RAMESH REDDY 08/10/2024 10:16:07

58 Years Male SRINIVASA HEART CENTRE,HNK,WGL.

Rate	67	. SINUS RHYTHM.....normal P axis, V-rate 50- 99
RR	896	. SHORT PR INTERVAL.....PR <110mS
PR	109	. ABNORMAL R-WAVE PROGRESSION, EARLY TRANSITION.....QRS area>0 in V2
QRSD	82	. BASELINE WANDER IN LEAD(S) V2,V3,V4,V5,V6
QT	387	
QTcB	409	
QTcF	401	
--AXIS--		
P	48	
QRS	25	
T	35	

- BORDERLINE ECG -

12 Lead; Standard Placement Unconfirmed Diagnosis



Device: Speed: 25 mm/sec Limb: 10 mm/mV Chest: 10.0 mm/mV F 60~ 0.15-150 Hz 100B CL P?